Fig. 1



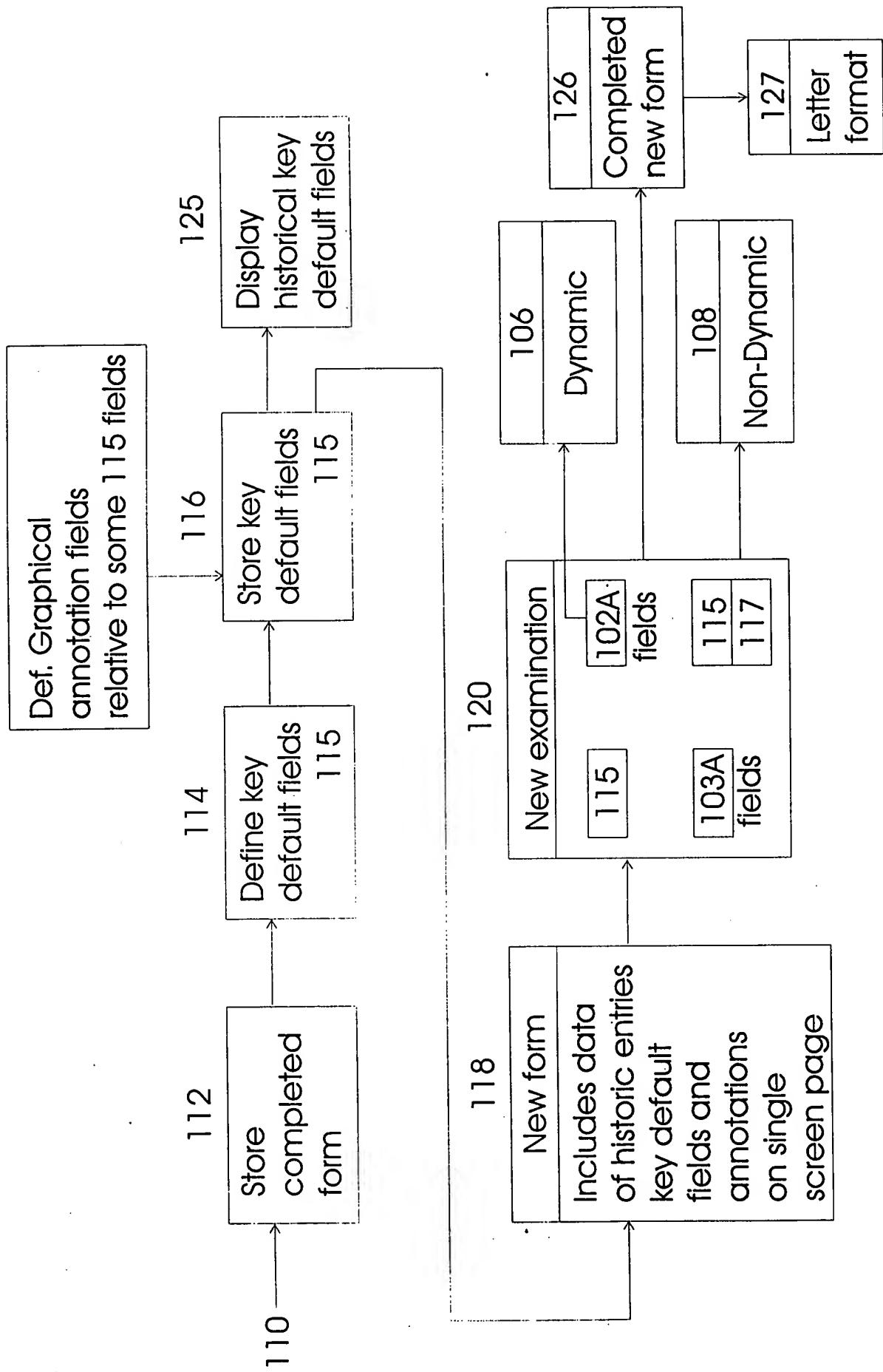

2

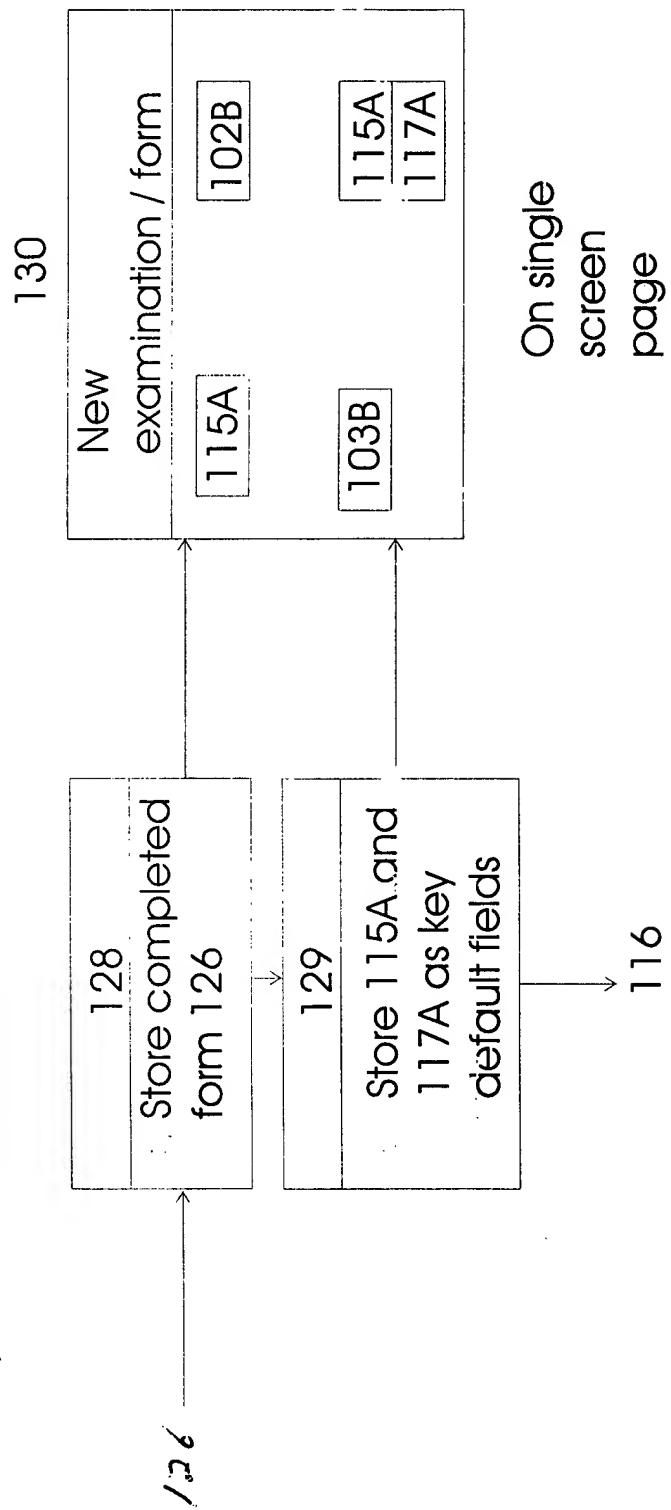

Fig. 3

正四三五二一〇

4
Fig.

101

၁၁၁

卷之三

6
六

丁巳年夏月

Subject No.		Date		Prescription No.		Name of the Product		Strength		Quantity		Expiry Date		Remarks	
SDL 100	Apitha Novocaine ASA	01/05/1997	01/05/1997	01/05/1997	01/05/1997	Acular	Acular	0.25%	0.05 ml	10	10	01/05/2000	01/05/2000	Normal	Normal
SDL 100	Alphagen	01/05/1997	01/05/1997	01/05/1997	01/05/1997	Alomide	Alomide	0.25%	0.05 ml	10	10	01/05/2000	01/05/2000	Normal	Normal
SDL 100	Asophine	01/05/1997	01/05/1997	01/05/1997	01/05/1997	Asophine	Asophine	0.25%	0.05 ml	10	10	01/05/2000	01/05/2000	Normal	Normal
SDL 100	Bolegan	01/05/1997	01/05/1997	01/05/1997	01/05/1997	Bolegan	Bolegan	0.25%	0.05 ml	10	10	01/05/2000	01/05/2000	Normal	Normal
SDL 100	Betapic	01/05/1997	01/05/1997	01/05/1997	01/05/1997	Betapic	Betapic	0.25%	0.05 ml	10	10	01/05/2000	01/05/2000	Normal	Normal
SDL 100	Bion Teas	01/05/1997	01/05/1997	01/05/1997	01/05/1997	Bion Teas	Bion Teas	0.25%	0.05 ml	10	10	01/05/2000	01/05/2000	Normal	Normal
SDL 100	Blaphamids	01/05/1997	01/05/1997	01/05/1997	01/05/1997	Blaphamids	Blaphamids	0.25%	0.05 ml	10	10	01/05/2000	01/05/2000	Normal	Normal
SDL 100	Clickain	01/05/1997	01/05/1997	01/05/1997	01/05/1997	Clickain	Clickain	0.25%	0.05 ml	10	10	01/05/2000	01/05/2000	Normal	Normal
SDL 100	Confapofen Ointment	01/05/1997	01/05/1997	01/05/1997	01/05/1997	Confapofen Ointment	Confapofen Ointment	0.25%	0.05 ml	10	10	01/05/2000	01/05/2000	Normal	Normal
SDL 100	Condapofen Sol.	01/05/1997	01/05/1997	01/05/1997	01/05/1997	Condapofen Sol.	Condapofen Sol.	0.25%	0.05 ml	10	10	01/05/2000	01/05/2000	Normal	Normal
SDL 100	PERAL	01/05/1997	01/05/1997	01/05/1997	01/05/1997	PERAL	PERAL	0.25%	0.05 ml	10	10	01/05/2000	01/05/2000	Normal	Normal
SDL 100	Cyclofyt 1%	01/05/1997	01/05/1997	01/05/1997	01/05/1997	Cyclofyt 1%	Cyclofyt 1%	0.25%	0.05 ml	10	10	01/05/2000	01/05/2000	Normal	Normal
SDL 100	Diamex 25 mg	01/05/1997	01/05/1997	01/05/1997	01/05/1997	Diamex 25 mg	Diamex 25 mg	0.25%	0.05 ml	10	10	01/05/2000	01/05/2000	Normal	Normal
SDL 100	Norme	01/05/1997	01/05/1997	01/05/1997	01/05/1997	Norme	Norme	0.25%	0.05 ml	10	10	01/05/2000	01/05/2000	Normal	Normal
SDL 100	Queso F.M. Forte	01/05/1997	01/05/1997	01/05/1997	01/05/1997	Queso F.M. Forte	Queso F.M. Forte	0.25%	0.05 ml	10	10	01/05/2000	01/05/2000	Normal	Normal
SDL 100	Indene F.A.L	01/05/1997	01/05/1997	01/05/1997	01/05/1997	Indene F.A.L	Indene F.A.L	0.25%	0.05 ml	10	10	01/05/2000	01/05/2000	Normal	Normal
SDL 100	Clear-	01/05/1997	01/05/1997	01/05/1997	01/05/1997	Clear-	Clear-	0.25%	0.05 ml	10	10	01/05/2000	01/05/2000	Normal	Normal
SDL 100	Deep	01/05/1997	01/05/1997	01/05/1997	01/05/1997	Deep	Deep	0.25%	0.05 ml	10	10	01/05/2000	01/05/2000	Normal	Normal
SDL 100	Normal.	01/05/1997	01/05/1997	01/05/1997	01/05/1997	Normal.	Normal.	0.25%	0.05 ml	10	10	01/05/2000	01/05/2000	Normal	Normal
SDL 100	Clear.	01/05/1997	01/05/1997	01/05/1997	01/05/1997	Clear.	Clear.	0.25%	0.05 ml	10	10	01/05/2000	01/05/2000	Normal	Normal
Subject No.		Date		Prescription No.		Name of the Product		Strength		Quantity		Expiry Date		Remarks	
SDL 100		01/05/1997		01/05/1997		Phenylephrine 2.5%		0.25%		0.5 ml		01/05/2000		Normal	
SDL 100		01/05/1997		01/05/1997		Pilocarpine		0.25%		0.5 ml		01/05/2000		Normal	
SDL 100		01/05/1997		01/05/1997		PolyProl		0.25%		0.5 ml		01/05/2000		Normal	
SDL 100		01/05/1997		01/05/1997		Pred Forte		0.25%		0.5 ml		01/05/2000		Normal	
SDL 100		01/05/1997		01/05/1997		Pred Mild		0.25%		0.5 ml		01/05/2000		Normal	
SDL 100		01/05/1997		01/05/1997		Propine		0.25%		0.5 ml		01/05/2000		Normal	
SDL 100		01/05/1997		01/05/1997		Sudacetamide 10%		0.25%		0.5 ml		01/05/2000		Normal	
SDL 100		01/05/1997		01/05/1997		Tear Naturale II		0.25%		0.5 ml		01/05/2000		Normal	
SDL 100		01/05/1997		01/05/1997		Tearopic NE		0.25%		0.5 ml		01/05/2000		Normal	
SDL 100		01/05/1997		01/05/1997		Tearopic		0.25%		0.5 ml		01/05/2000		Normal	
SDL 100		01/05/1997		01/05/1997		Tebredox Ointment		0.25%		0.5 ml		01/05/2000		Normal	
SDL 100		01/05/1997		01/05/1997		Tebredox		0.25%		0.5 ml		01/05/2000		Normal	
SDL 100		01/05/1997		01/05/1997		Tebredox Ointment		0.25%		0.5 ml		01/05/2000		Normal	
SDL 100		01/05/1997		01/05/1997		Tebredox		0.25%		0.5 ml		01/05/2000		Normal	
SDL 100		01/05/1997		01/05/1997		Tebredox Ointment		0.25%		0.5 ml		01/05/2000		Normal	
SDL 100		01/05/1997		01/05/1997		Tebredox Sol.		0.25%		0.5 ml		01/05/2000		Normal	
SDL 100		01/05/1997		01/05/1997		Neocelodrin Ointment		0.25%		0.5 ml		01/05/2000		Normal	
SDL 100		01/05/1997		01/05/1997		Neocelodrin Sol.		0.25%		0.5 ml		01/05/2000		Normal	
SDL 100		01/05/1997		01/05/1997		Queso		0.25%		0.5 ml		01/05/2000		Normal	
SDL 100		01/05/1997		01/05/1997		Queso		0.25%		0.5 ml		01/05/2000		Normal	
SDL 100		01/05/1997		01/05/1997		Queso		0.25%		0.5 ml		01/05/2000		Normal	
SDL 100		01/05/1997		01/05/1997		Queso		0.25%		0.5 ml		01/05/2000		Normal	
SDL 100		01/05/1997		01/05/1997		Queso		0.25%		0.5 ml		01/05/2000		Normal	
SDL 100		01/05/1997		01/05/1997		Queso		0.25%		0.5 ml		01/05/2000		Normal	
SDL 100		01/05/1997		01/05/1997		Queso		0.25%		0.5 ml		01/05/2000		Normal	
SDL 100		01/05/1997		01/05/1997		Queso		0.25%		0.5 ml		01/05/2000		Normal	
SDL 100		01/05/1997		01/05/1997		Queso		0.25%		0.5 ml		01/05/2000		Normal	
SDL 100		01/05/1997		01/05/1997		Queso		0.25%		0.5 ml		01/05/2000		Normal	
SDL 100		01/05/1997		01/05/1997		Queso		0.25%		0.5 ml		01/05/2000		Normal	
SDL 100		01/05/1997		01/05/1997		Queso		0.25%		0.5 ml		01/05/2000		Normal	
SDL 100		01/05/1997		01/05/1997		Queso		0.25%		0.5 ml		01/05/2000		Normal	
SDL 100		01/05/1997		01/05/1997		Queso		0.25%		0.5 ml		01/05/2000		Normal	
SDL 100		01/05/1997		01/05/1997		Queso		0.25%		0.5 ml		01/05/2000		Normal	
SDL 100		01/05/1997		01/05/1997		Queso		0.25%		0.5 ml		01/05/2000		Normal	
SDL 100		01/05/1997		01/05/1997											

101 FIG. 7

1022880-02204

126 FIG. 88

FIG. 6